

FIG. 1

FIRST CASE: MANAGEMENT OF LOSS OF ATRIAL CAPTURE OR OF AVB

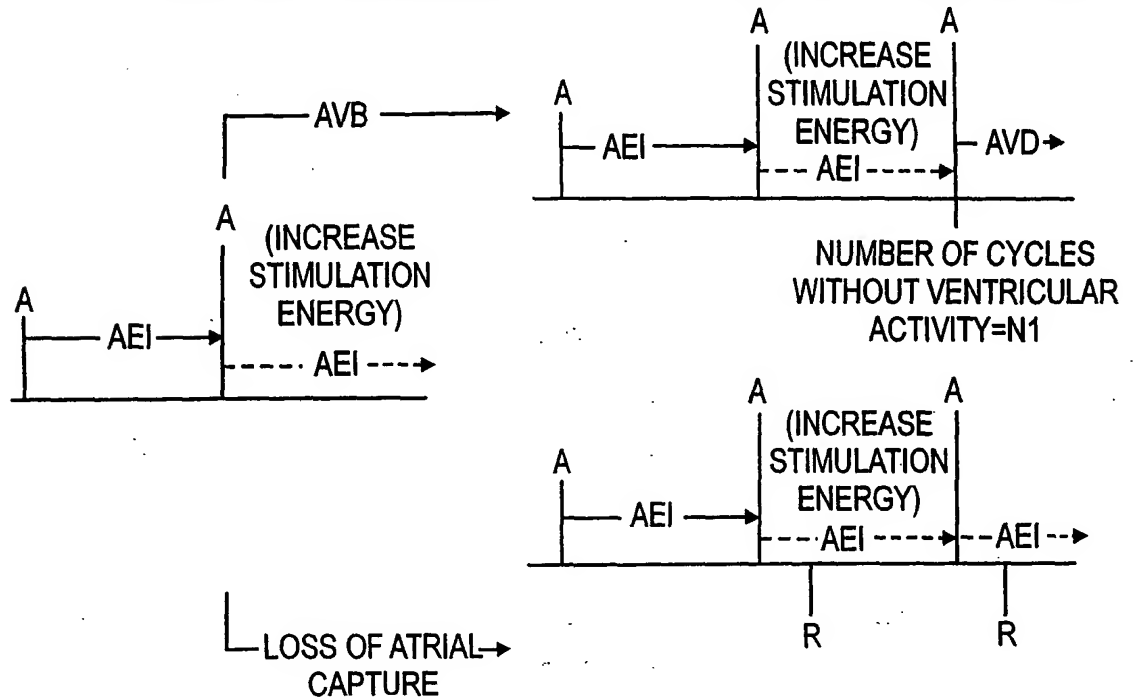

FIG. 2

SECOND CASE: MANAGEMENT OF LOSS OF ATRIAL CAPTURE OR OF AVB

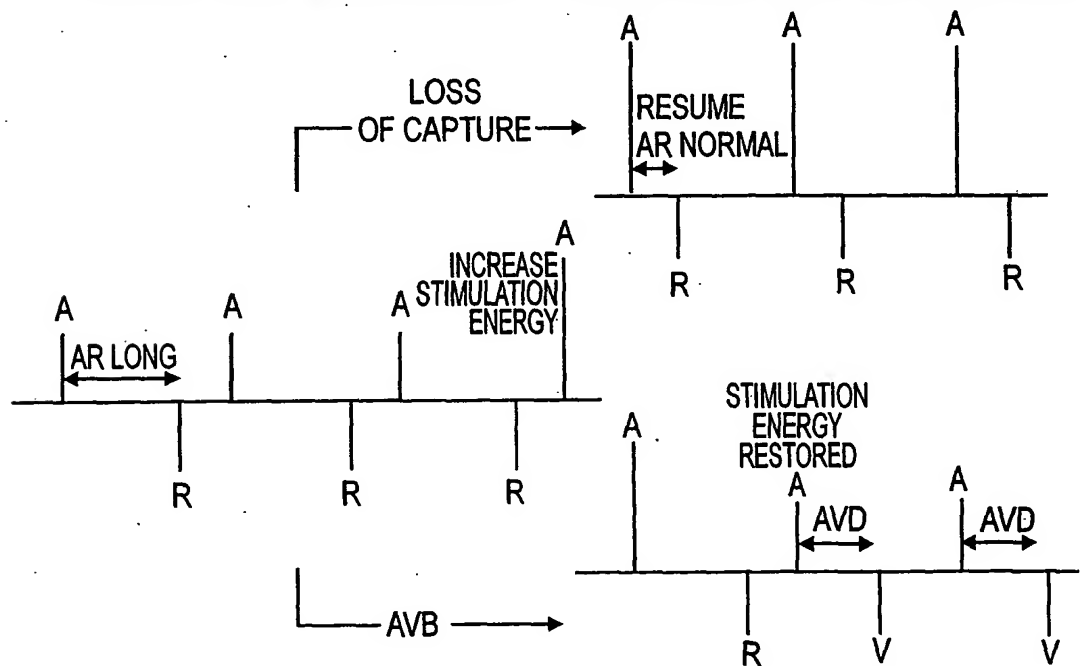

FIG. 3

THIRD CASE: MANAGEMENT OF LOSS OF ATRIAL CAPTURE OR OF AVB

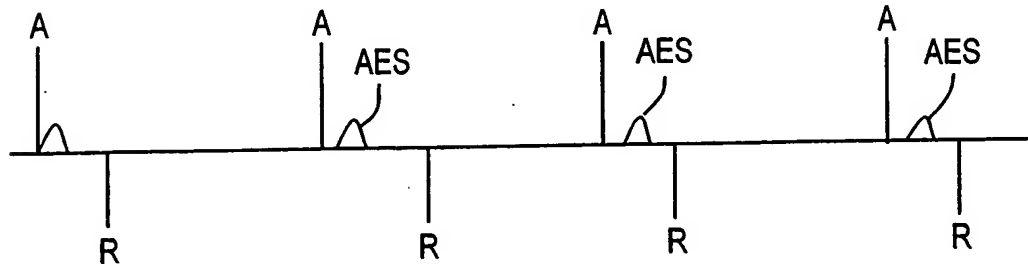

FIG. 4

**FIRST CASE: SUSPICION OF LOSS OF ATRIAL DETECTION
(VENTRICLE NOT PRECEDED BY ATRIAL AND NO RR ACCELERATION)**

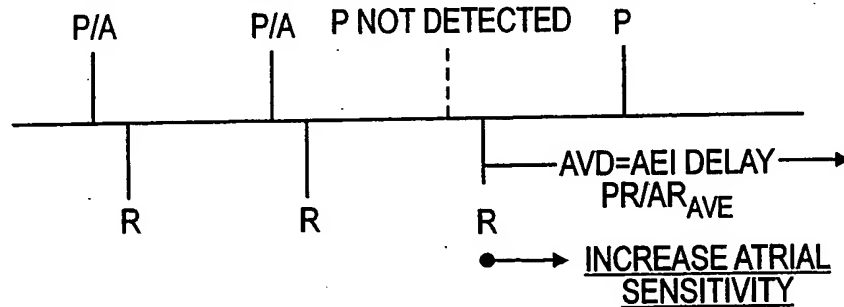

FIG. 5

**SECOND CASE: SUSPICION OF LOSS OF ATRIAL DETECTION
(REDUCTION OF AR DELAY)**



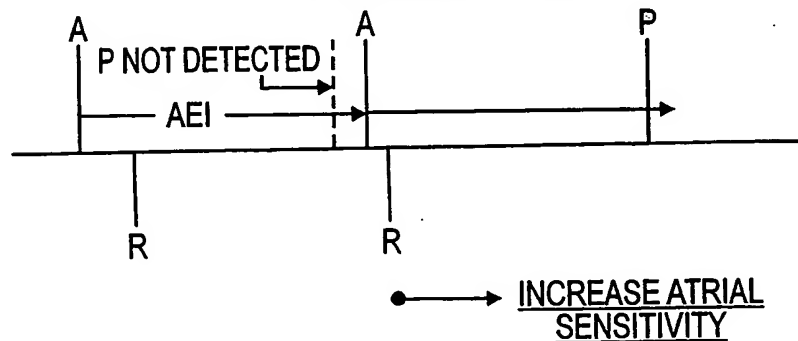

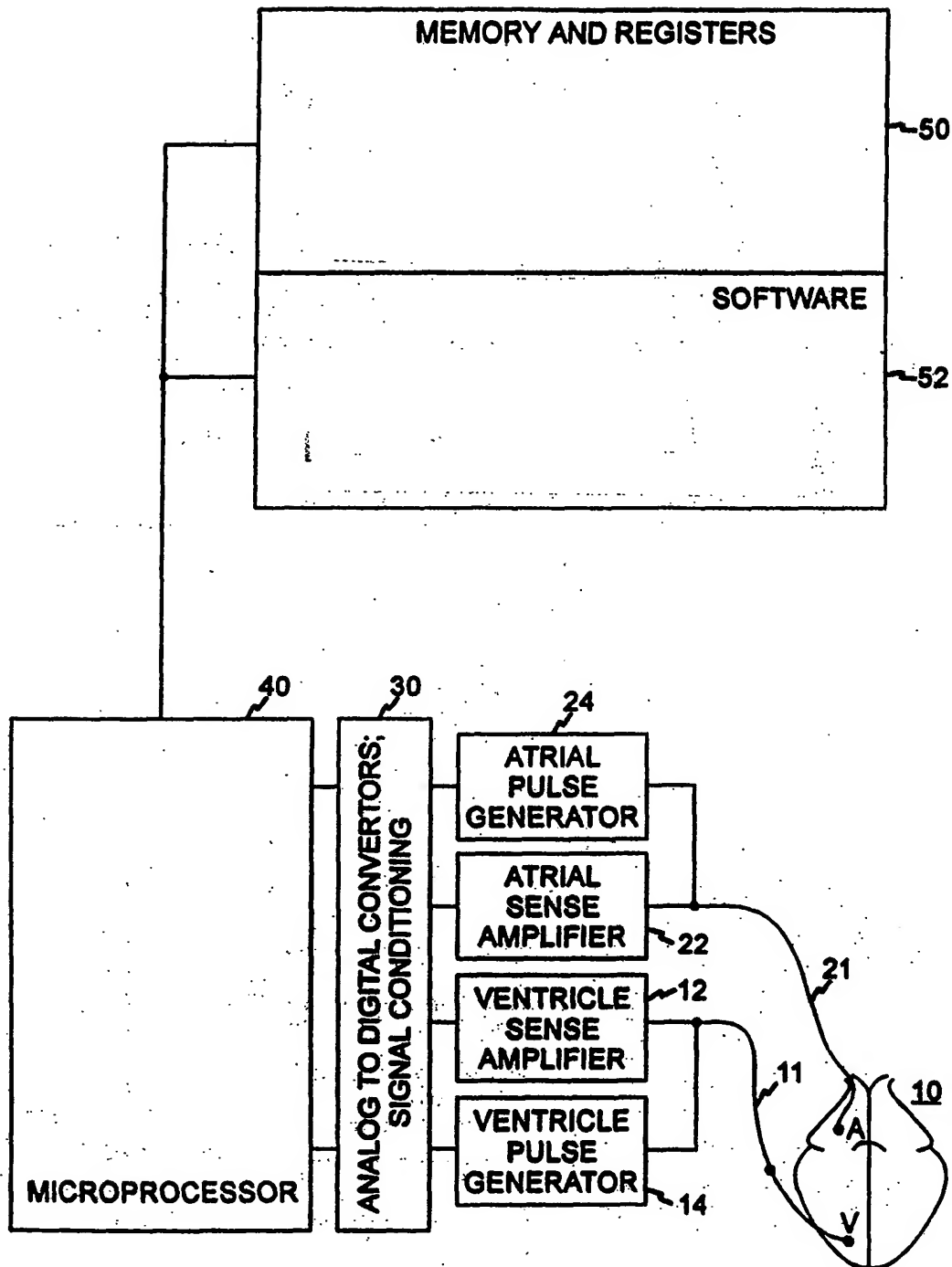

FIG. 6